

FUNDamentals of Hematology:

What, When and Why?

Eric Morissette DVM, Dipl. ACVP (Clinical Pathology)

A comprehensive complete blood count (CBC) test consists of 2 components

A quantitative CBC and a qualitative blood smear¹



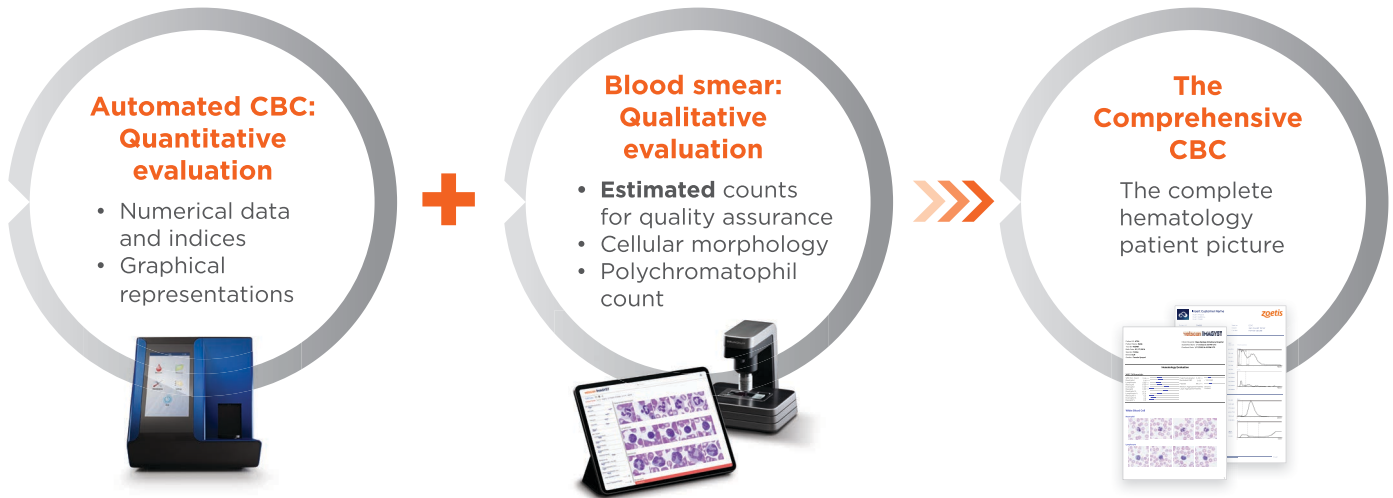

Ideally, a blood smear evaluation should be performed as a part of every CBC¹

At a minimum, blood smears must be performed:

- On every sick patient
- In each instance of abnormal counts or automated cell count flags

Automated cell count flag	Abnormality
Red blood cells (RBCs)	Anemia ^{2,3}
White blood cells (WBCs)	Cancer, infection, inflammation ^{2,3}
Platelets (PLTs)	Disease and clumping ³

Why aren't blood smears performed more often?⁴

- Lack of experience preparing blood smears
- Time- and labor-intensive process
- Lack of confidence and experience with interpretation
- Assumption that automated count is correct



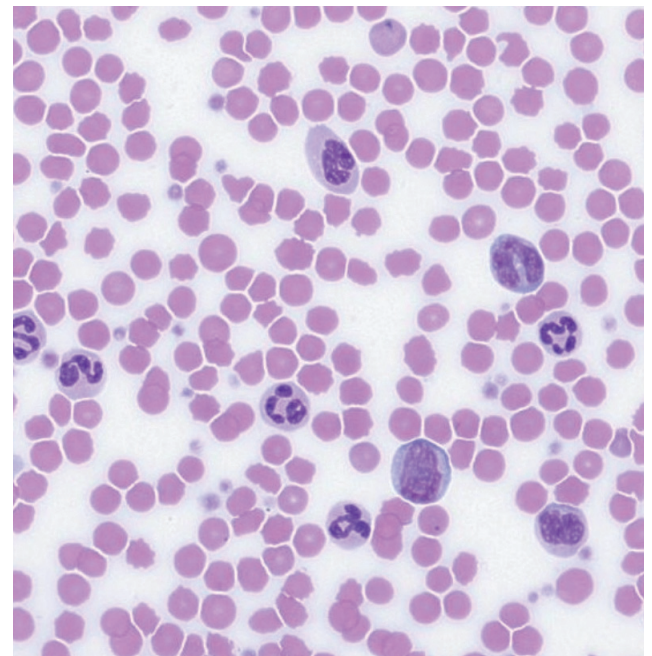

High-resolution image from VETSCAN IMAGYST™.

A blood smear evaluation **should not be utilized** as a replacement for an automated cell count. If properly maintained, automated analyzers are more precise and accurate than manual cell counts.⁵

Failure to perform blood smears can lead to errors in clinical decisions

Blood smears inform clinical decisions and enable veterinarians to⁶⁻⁹:

- Confirm automated CBC results
- Assure quality
- Provide additional insights on cell morphology to guide diagnosis and treatment

Morphological changes that may be identified by a blood smear^{1,5,10*}:

Red blood cells (RBCs)	White blood cells (WBCs)	Platelets (PLTs)
Polychromasia [†]	Left shift (increased neutrophil band cells)	Macroplatelets [†]
Anisocytosis	Toxic changes	
Spherocytes	Reactive lymphocytes	
Heinz bodies	Blast cells	PLT clumping [†]
Fragmented RBCs		
Nucleated RBCs [†]	Mast cells	
RBC parasites		

*Table includes common examples and is not intended to be an exhaustive list.

†Indicates morphological changes currently identified by VETSCAN IMAGYST™ artificial intelligence (AI) blood smear analysis. Other morphology can be assessed via VETSCAN IMAGYST digital cytology image transfer.

Integrating VETSCAN IMAGYST into a complete, in-hospital hematology solution



Use any point-of-care hematology analyzer

The VETSCAN® HM5 is an easy-to-use option that reports a full, 5-part CBC differential with 22 parameters in <4 minutes



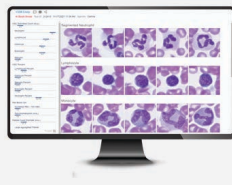

VETSCAN IMAGYST artificial intelligence (AI) technology can review blood smears automatically and quickly

- Confirm automated cell counts
- Follow up on abnormal automated CBC results
- If abnormalities are observed, expert review via digital image transfer is available*



Access expert review by a Zoetis clinical pathologist when needed*

Digitally submit images for further evaluation beyond AI review, including:

- WBCs—left shifts, toxic changes, malignancy
- RBCs—morphology, inclusions
- PLTs—thrombocytopenia



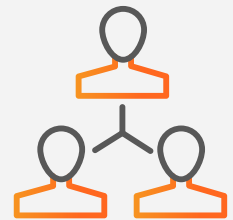

Optional complimentary consult

Obtain free consultations from veterinary specialists with the Zoetis Global Consultation Service whenever further guidance is needed†

*Option to send physical slide to our network of clinical pathologists as needed. Additional costs may apply.

†Service available through ZoetisDx platform. Speak to your Zoetis representative to learn more.

Request a demo today!



Learn more

References: 1. Villiers E. Introduction to haematology. In: Villiers E, Ristic J, eds. *BSAVA Manual of Canine and Feline Clinical Pathology*. 3rd ed. British Small Animal Veterinary Association; 2016:27-37. 2. Kahn CM, Line S, Aiello SE. Diagnostic procedures for the private practice laboratory. In: Kahn CM, Line S, Aiello SE, eds. *The Merck Veterinary Manual*. 10th ed. Merck & Co., Inc.; 2010:1487-1492. 3. Barger AM. The complete blood cell count: a powerful diagnostic tool. *Vet Clin North Am Small Anim Pract*. 2003;33(6):1207-1222. doi:10.1016/s0195-5616(03)00100-1. 4. Data on file, VETSCAN IMAGYST Global Acquisition Study, 2021, Zoetis Inc. 5. Harvey JW. Hematology procedures. In: Harvey JW, ed. *Veterinary Hematology: A Diagnostic Guide and Color Atlas*. Elsevier Inc.; 2012:11-32. 6. Zabolotzky SM, Walker DB. Peripheral blood smears. In: Cowell R, Valenciano Amy, eds. *Cowell and Tyler's Diagnostic Cytology and Hematology of the Dog and Cat*. 5th ed. Elsevier Inc.; 2020:438-467. 7. Weiss DJ, Tvedten H. The complete blood count, bone marrow examination, and blood banking: general comments and selected techniques. In: Willard MD, Tvedten H, eds. *Small Animal Clinical Diagnosis by Laboratory Methods*. 5th ed. Elsevier Inc.; 2012:12-37. 8. Stirn M, Moritz A, Bauer N. Rate of manual leukocyte differentials in dog, cat and horse blood samples using ADVIA 120 cytograms. *BMC Vet Res*. 2014;10:125. doi:10.1186/1746-6148-10-125. 9. Sharkey L, Heinrich D. In-clinic hematology: the blood film review. *Today's Veterinary Practice*. Published 2015. Accessed January 5, 2022. <https://todaysveterinarypractice.com/in-clinic-hematology-the-bloodfilm-review/>. 10. Weiser G. Laboratory technology for veterinary medicine. In: Thrall MA, Weiser G, Allison RW, Campbell TW, eds. *Veterinary Hematology and Clinical Chemistry*. 2nd ed. John Wiley & Sons, Inc.; 2012:3-33.

All trademarks are the property of Zoetis Services LLC or a related company or a licensor unless otherwise noted.
© 2022 Zoetis Services LLC. All rights reserved. DIA-00501

zoetis